



Carotid Duplex Report

Patient Name: GARZA, DONNA
DOB: 7-Jun-59

Physician: SCANLAN
Exam Date: 9-Apr-21

Right	ICA	CCA
*PSV:	58	53
*EDV:	22	10
RICA STENOSIS:	< 20%	

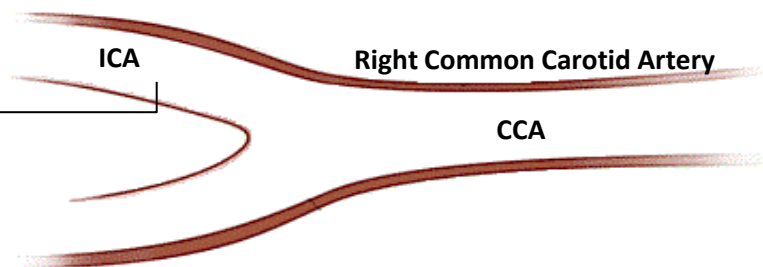

Left	ICA	CCA
*PSV:	40	53
*EDV:	16	16
LICA STENOSIS:	< 20%	

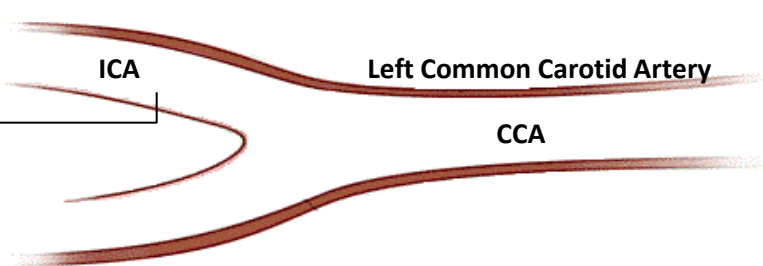

Left Vertebral Artery
Velocity: 35
Direction: Antegrade

Right Vertebral Artery
Velocity: 38
Direction: Antegrade

Vertebral Artery



COMMENT: Dynamic ultrasound scanning of the neck was performed with carotid duplex (Doppler & B-Mode ultrasound) arterial analysis including color flow and spectral analysis; Impression: Normal bilateral carotid duplex ultrasound exam.

Physicians Signature: _____



